



UNIVERSITATEA DE ȘTIINȚE AGRICOLE ȘI MEDICINĂ VETERINARĂ DIN CLUJ-NAPOCA

Facultatea de Medicină Veterinară

Calea Mănăștur 3-5, 400372, Cluj Napoca

Tel: 0264-596.384, Fax: 0264-598.792

www.usamvcluj.ro



Ciprian OBER, DVM, PhD, Conf.

Department of Surgery

Faculty of Veterinary Medicine Cluj-Napoca

Email: ciprian.ober@usamvcluj.ro

Owner: Raluca Dan

Patient: Ginny, mixed breed female dog, 2,5 years-old

History - unknown

Physical examination:

moderate swelling, valgus of the right carpal joint with limited range of motion

lack of nociception on lateral right digits, but elbow flexion is present

Imagistic: - *radiology*

Diagnosis: right carpal joint hyperflexion and most probably brachyal plexus trauma

Recommendations:

carpal orthosis/brace until maturity

pancarpal arthrodesis is a palliative option when adult

Prognosis: guarded

Cost for pancarpal arthrodesis: 600 euros

Image size: 1426 x 2004
View size: 1169 x 886
Window Level / Window Width

9261
FGinny Metis Canina 01.05.2021
Ginny Metis Canina -



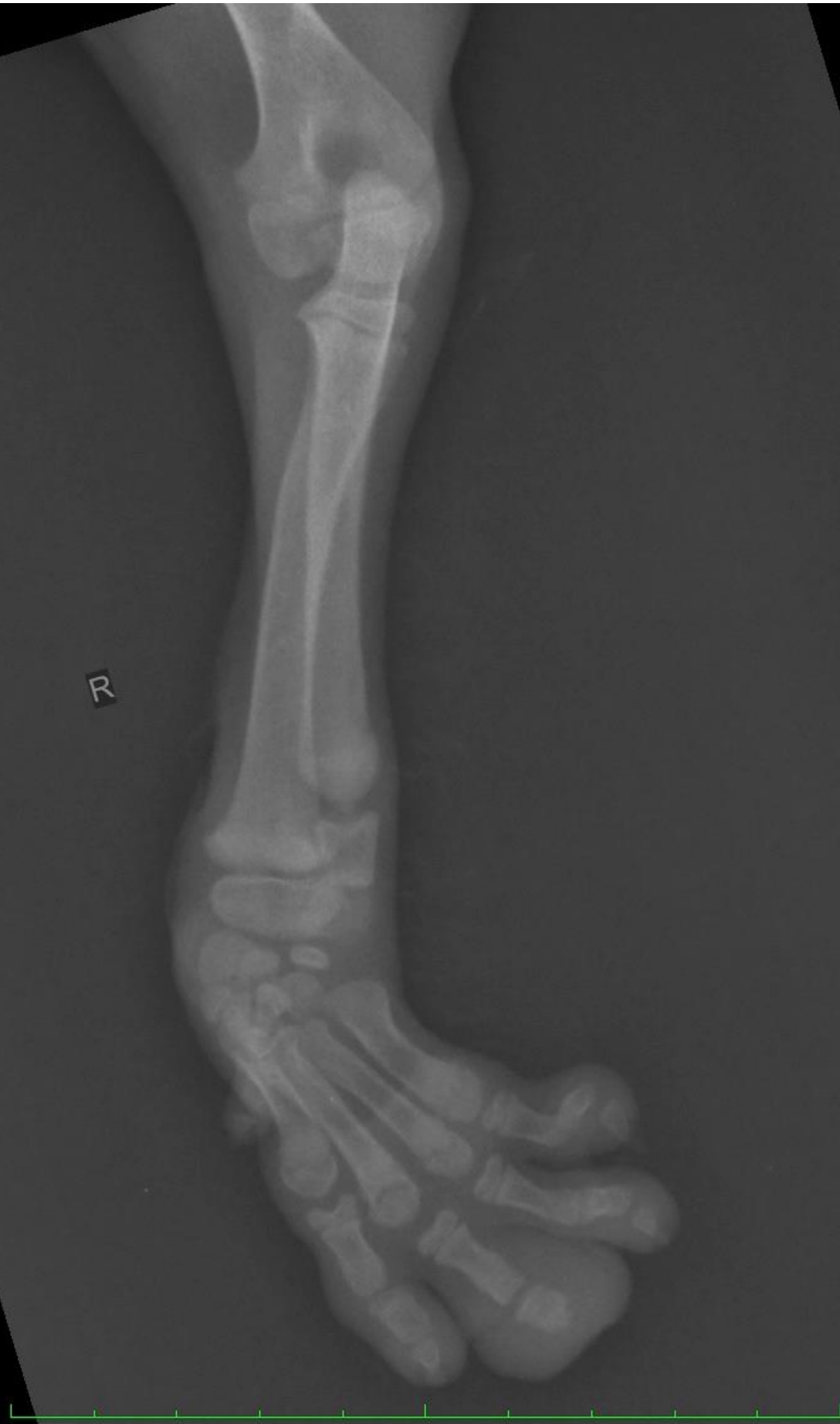

Zoom: 65% Angle: 73
Im: 1/1
Uncompressed

08.07.2021, 13:50:27
Made in Horos

Image size: 1226 x 2572
View size: 1169 x 886
Window Level / Window Width

9261
FGirny Metis Canina 01.05.2021
Girny Metis Canina -



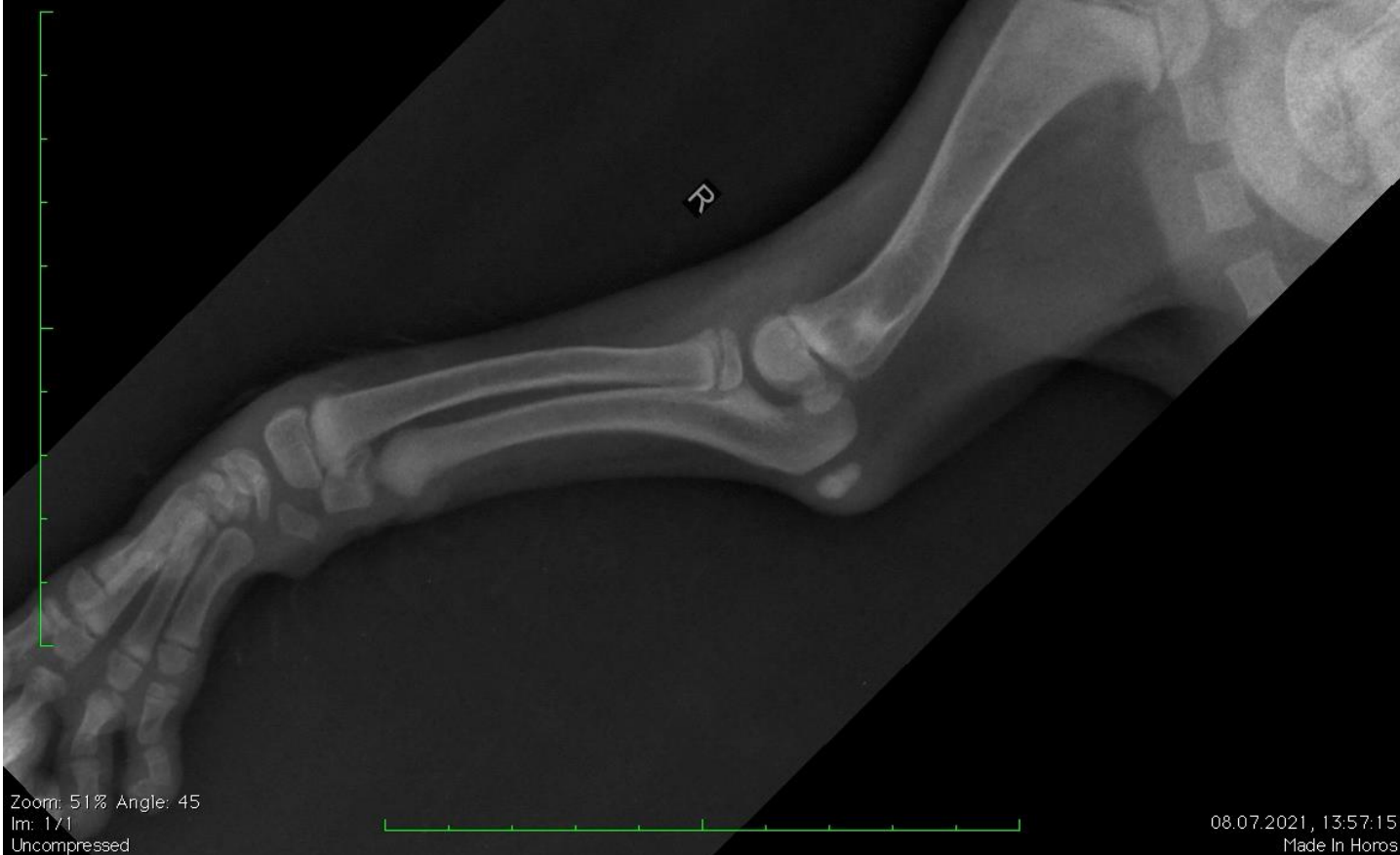

Zoom: 51% Angle: 45
Im: 1/1
Uncompressed

08.07.2021, 13:57:15
Made In Horos